

## Contact dermatitis secondary to artificial eyelashes

Category(ies): [Oculoplastics](#)

Contributor: [Jesse Vislisel, MD](#)

Photographer: [Stefani Karakas, CRA](#)



This patient developed contact dermatitis from the adhesive used to attach these artificial eyelashes which were placed at a local beauty salon.



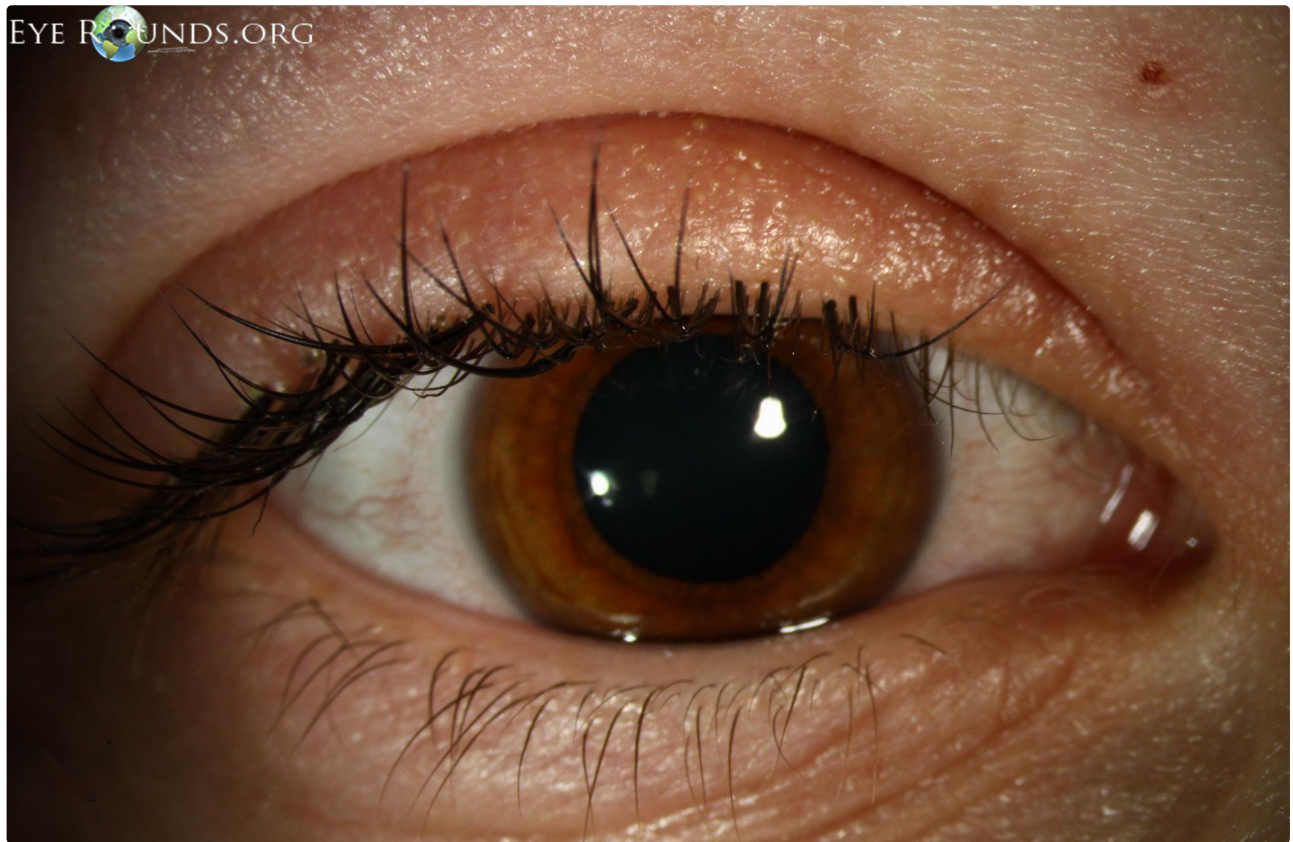

Artificial Lashes - Contact Dermatitis

[Enlarge](#)

[Download](#)



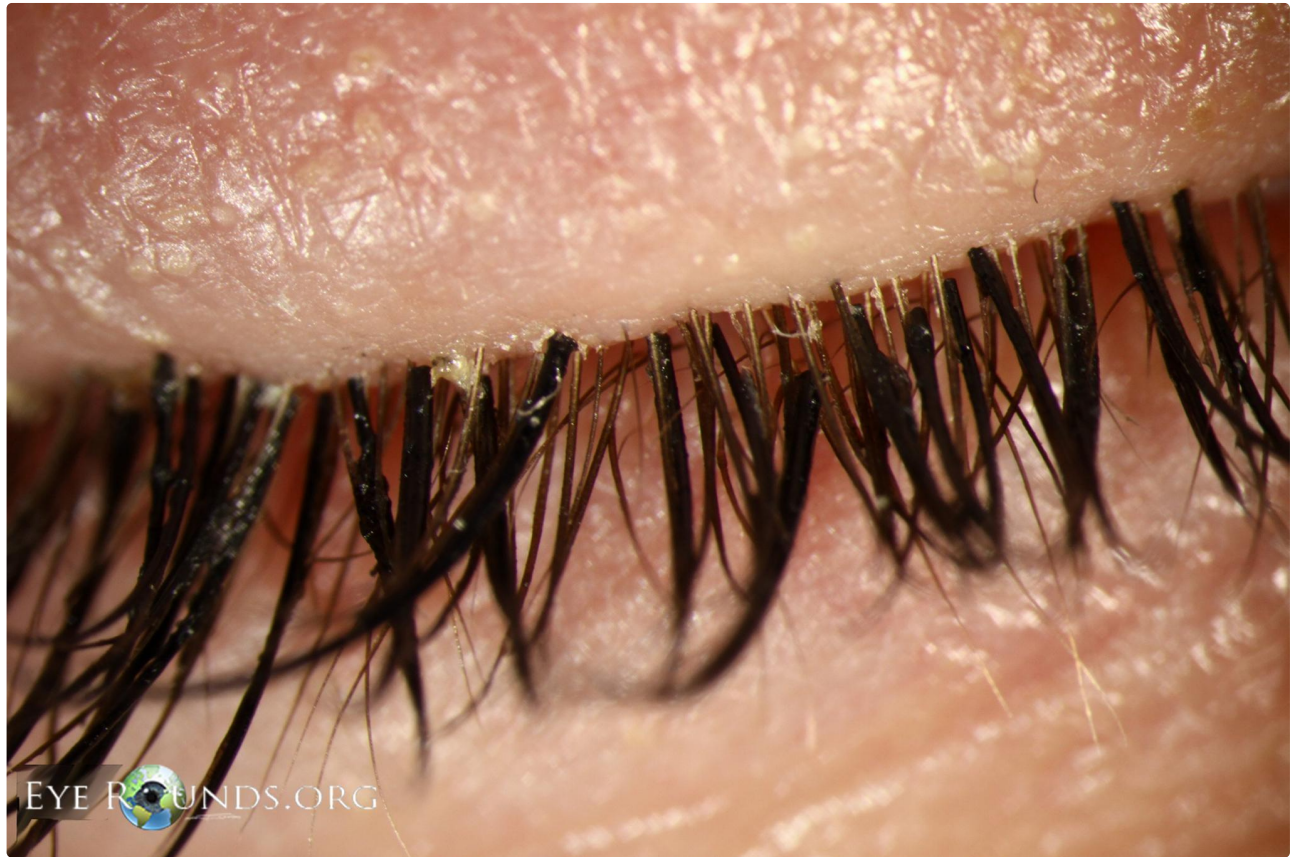

Artificial Lashes - Contact Dermatitis | Zoomed

[Enlarge](#)

[Download](#)

### Image Permissions:



Ophthalmic Atlas Images by [EyeRounds.org](#), [The University of Iowa](#) are licensed under a [Creative Commons Attribution-NonCommercial-NoDerivs 3.0 Unported License](#).

### Address

University of Iowa  
Roy J. and Lucille A. Carver College  
of Medicine  
Department of Ophthalmology and  
Visual Sciences  
200 Hawkins Drive  
Iowa City, IA 52242

### Legal

Copyright © 2019 The University of  
Iowa. All Rights Reserved  
Report an issue with this page  
Web Privacy Policy |  
Nondiscrimination Statement

### Related Links

Cataract Surgery for Greenhorns  
EyeTransillumination  
Gonioscopy.org  
Iowa Glaucoma Curriculum  
Iowa Wet Lab  
Patient Information  
Stone Rounds

### EyeRounds Social Media

Follow



Receive notification of new cases,  
sign up here  
Contact Us

